

Giant cell tumor. A case report

Miguel Angel Breton M.D.
Luis Fernandez de Córdova M.D.
Obed Grajeda M.D.

Mexico City, Mexico

Case Report

Plastic Surgery



Background: Although most tumors of the hand can be diagnosed clinically with a high degree of accuracy, not infrequently the histologic diagnosis may be considerably different than anticipated. Surprised recently by several kinds of hand tumors we were stimulated to review our experience at Juarez Hospital of Mexico, a third level hospital in Mexico City. The importance of this case is to highlight the plastic surgeon's experience in hand surgery for the proper management and dissection of tumors of this type to respect healthy anatomy and avoid injury to neurovascular structures that can even lead to amputations. The experience of the hospital's hand surgeons has proven over years that tissue preservation is of vital importance to recover proper function of the affected hand and prevent recurrences. The use of magnifying glasses during the approach helps prevent injuries during surgery. As well as an adequate imaging service that has experience in imaging this type of tumor and distinguishes between the anatomical structures involved for an adequate surgical approach.

Keywords: hand surgery, giant, cell, tumor, tendon, sheath.

Proper treatment depends upon accurate diagnosis. The numerous tissues contained in the small volume of the hand makes the exact tissue of origins of a lesion difficult to ascertain without biopsy¹

The tumor pathology of my thoracic limb is diverse in location, form, origin, clinical presentation, progression, and treatment. The presence of benign as well as malignant tumor lesions is of clinical importance due to the differences in treatment modalities and, therefore, the functional prognosis of the hand. At the onset of symptoms, the common symptoms of lesions in the upper middle arm are usually treated by other medical professionals before a hand specialist, where the clinical presentation changes. Appropriate pre- and post-treatment can influence the prognosis as well as the patient's aesthetics. Benign lesions in the hand far outnumber malignancies, and this form significantly underestimates malignant pathology².

Giant cell tumor of tendon sheath (GCTS) is a common lesion of the digits, it is the second most common tumor of the hand after ganglia. Age of presentation is between 30 and 50 years, with a clear female predilection. Typical location is the volar aspect of the hand with a propensity for involvement of the radial three digits and the distal interphalangeal joints³.

Giant cell tumor of the tendon sheath has had many names including pigmented villonodular tenosynovitis, xanthoma fibrous, xanthosarcoma, fibroma of the tendon and localized nodular synovitis.

Traumatic, neoplastic, inflammatory and metabolic causes have been proposed as causes but it is best considered idiopathic. There is no report of becoming malignant. It is characterized histologically by a diverse cell population, including round stromal cells, multinucleated giant cells, and lipid-laden foam cells with deposits of hemosiderin.⁴

Morphologically has also been classified into a localized nodular type seen more commonly in the hand and a diffuse type usually seen in larger joints which is multicentric or has satellite lesion without encapsulation. Although uncommon, interosseous invasion of Giant cell tumors is another morphological factor associated with recurrence. Bony invasion is suspected when radiographs demonstrate a multilocular bone defect and coarse sclerotic trabeculae.

Usually the clinical starts as slow-growing, firm with no history of trauma and no associated numbness or tingling painless nodule, however they may affect by proximity with digital nerves or mechanically interfere with hand function⁵.

They are less mobile and do not transilluminate unlike ganglions. The affected hand was dominant in two thirds of the cases⁶.

Marginal excision is the treatment of choice; recurrence after marginal excision ranges from 5 to 50%, probably related to the presence of satellite lesion or incomplete excision.⁷

Giant-cell tumour is more common in female in a ratio of 3:2 among the ages of 30 and 50 years.

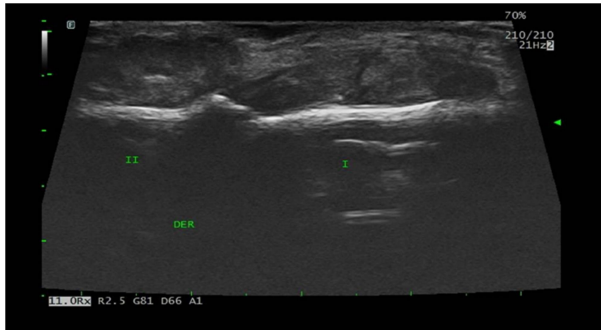

Figure 1. Ultrasound of giant cell tumor of the tendon sheath.

GTCTS Is a benign lesion that usually presents in adults and doesn't affect childrens usually. it mostly occurs in the hands, mainly in the radial fingers, frequently close to the distal interphalangeal joint. Although they can also affect the extensor aspect, tumors prefer the flexor aspect of the hand. Can be lateral or circumferential. Other sites may be affected with less frequency such as the hip, ankle, knee and foot.⁸

Giant-cell tumour is more common in female in a ratio of 3:2 among the ages of 30 and 50 yeas. GTCTS Is a benign lesion that usually presents in adults and doesn't affect childrens usually. it mostly occurs in the hands, mainly in the radial fingers, frequently close to the distal interphalangeal joint. Although they can also affect the extensor aspect, tumors prefer the flexor aspect of the hand. Can be lateral or circumferential. Other sites may be affected with less frequency such as the hip, ankle, knee and foot.⁸

Surgery is the first line of tratment, care must be taken to preserve tissue not affected by the tumor, It is frequently possible to remove the tumor en bloc due to the usual presence of a pseudocapsule, Hand surgeon should actively look for satellite lesions, and if present, these lesions and any suspected connection with the tumor must be removed. Instead of opening the entire site, satellite lesion can be removed using teasing technique, which utilizes gentle, slow dissection. Curettage to remove the cortical shell is recommended if bone degradation has been identify. Flexor and extensor tendons must be repaired if invaded by tumor. Therefore, a balance must be maintained between salvaging tissue and adequately removing tumour margins to prevent recurrences.

Increased recurrence has been associated with a distal joint location of the tumour and direct involvement of the tumour with the extensor or flexor tendon or joint capsule. This is likely due to the increased technical difficulty of excising tumours.¹¹ Complete surgical excision remains the gold standard treatment for GCTSS. Beside incomplete excision and joint envolvment there is no consensus on the effect and contribution identified risk factor for recurrence. Adequate surgical exposure and



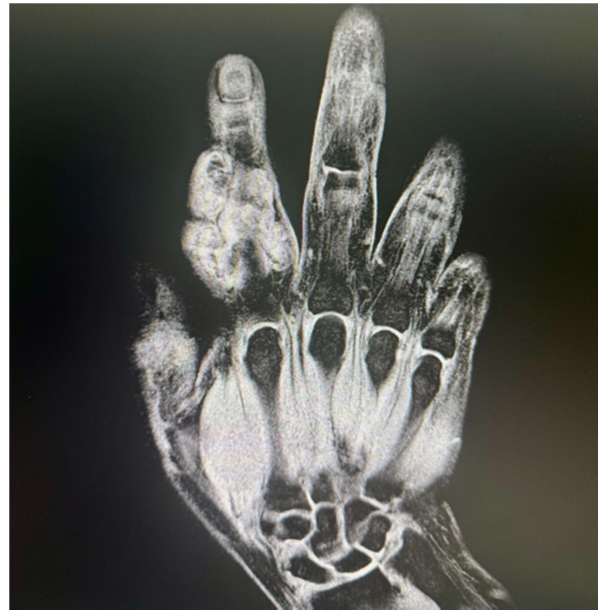

Figure 2. MRI of the affected hand.

meticulous dissection provided by magnification loupes are required to lower recurrence rates. Adjuvant therapies such as phenol treatment, radiation therapy and more recently monoclonal antibody therapy have been described to lower recurrence rates but more studies are needed to issue specific recommendations for their uses.¹²

Case report

We present the case of a 41-year-old female patient with a history of systemic arterial hypertension treated with amlodipine and losartan once a day. She began approximately a year ago with a growing, initially as a painless mass on the index finger of the right hand. The slow-growing tumor continued to increase in size and was accompanied by pain at the fingertip, as well as paresthesia during hand activity, limitation of range of motion and sensation of blocking or clicking. She comes to our office and after the medical examination (Figure 3), we request an ultrasound and an MRI to assess the involvement of the neurovascular unit of the finger prior to the surgical approach (Figure 1,2).

Patient underwent surgery with an S-shaped dorsal access approach above de middle phalanx and extending proximally to the proximal interphalangeal joint. With careful dissection it was observed that the lesion involved ulnar digital nerve, while sparing the extensor tendon complex (Figure 4).

After releasing the edges of the lesion, while avoiding vascular and nerve structure the tumor mass was sectioned horizontally so it could be removed completely (Figure 5). Subsequently, the specimen was sent for histopathological examination, which confirmed the diagnosis of GCTTS.

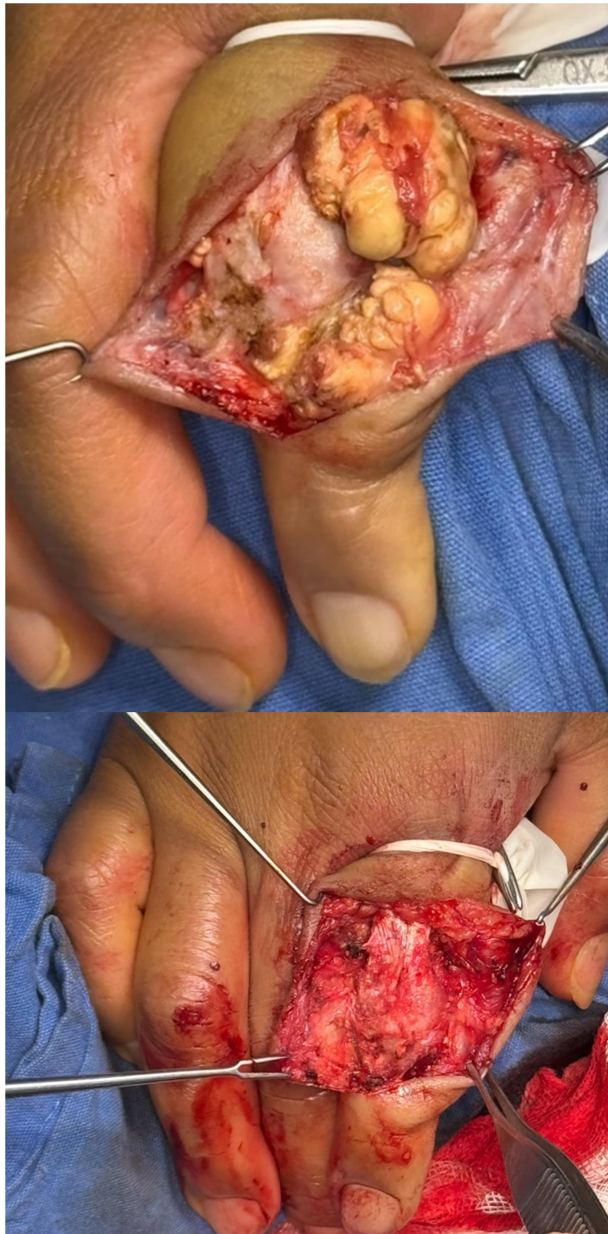

Figure 3. Upper. Intraoperative images of giant cell tumor. Lower. After complete resection.

It is worth noting that in this patient the tumor displaced the neurovascular structures and even surrounded them, so the plastic surgeon's expertise in hand surgery is the main point to highlight for the patient's adequate outcome.

The histopathological report confirmed the diagnosis of a GCTTS with a multilobulated appearance and a rough surface. When sectioned, the tumor exhibited a smooth surface and an ochre-yellow color alternating with light yellow areas, with a rubbery to semi-firm consistency.

In serial sections, stained with Hematoxylin-Eosin, no residual tissue is identified, only an area of non-encapsulated neoplastic lesion with irregular,

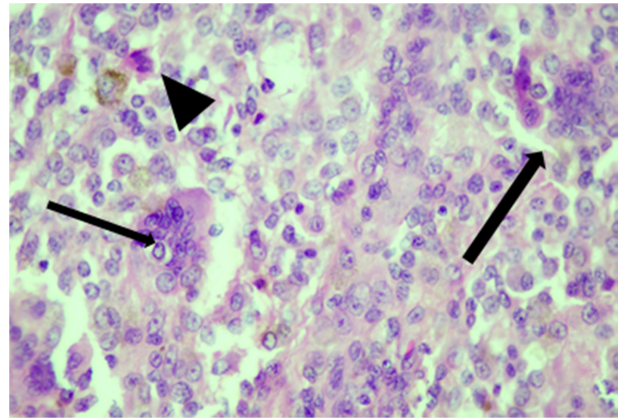

Figure 6. Presence of multinucleated osteoclast-like giant cells (arrows) and a stroma with abundant mononuclear cells with hemosiderophages (arrowhead).

poorly defined edges, a homogeneous, hypercellular appearance and abundant hemosiderin. At higher magnification, 3 cell populations are identified, which consist of multinucleated osteoclast-like giant cells, immersed in a stroma with abundant epithelioid-appearing cells (figure 6) and a single nucleus that resembles that of the previously mentioned giant cells, in addition to hemosiderophages and foamy macrophages (figure 7).

Discussion

Despite being a widely studied pathology, hand GCTTS treatment remains a challenge for the hand surgeon. The tumor may penetrate into joints bone cortices, can extend into tendon sheaths, and enclose neurovascular structures. Therefore establishing the balance between complete and aggressive tumour removal along with preservation of vital tissues should be attempted. However this can be technically challenging to attempt. Surgery should always be performed using magnifying loupes to distinguish between normal tissue and tumor mass to avoid injuries to adjacent healthy structures.

Follow-up was conducted through an outpatient clinic, with satisfactory results in terms of function and aesthetics. The patient remained tumor-free at the 1-year follow-up. We believe that the tissue preservation technique should be considered the standard of care.

This work represents a first step toward publishing a larger case series with longer follow-up and achieving a generalized treatment approach to restore function and prevent amputations and tumor recurrences.¹³

Systematic studies have reported a recurrence rate of around 45%. The main factors associated with this recurrence are type II or diffuse lesions, location primarily in the interphalangeal joint of the first finger and the distal interphalangeal joint of the other fingers,

as well as location in the flexor sheaths. What we consider to be one of the main factors is the involvement of neurovascular structures, which prevents adequate dissection of the entire tumor.

There is a tendency for the association with degenerative joint diseases due to the increase in histocytes, which makes complete dissection difficult and increases recurrence.¹⁴

Criteria for more aggressive adjuvant approaches such as radiotherapy should be standardized to reduce the risk of recurrence without increasing the risk of neurovascular injury.

Conclusion

During the investigation the following points were identified: 1.- Clinical examination and a detailed medical history can be decisive in having an accurate clinical suspicion, but imaging studies remain important, especially in abnormal clinical presentations with pain or atypical cases, in addition to allowing for the distinction between adjacent structures for planning and a more accurate therapeutic approach.

2.- As described by Breton et al 2008, Giant cell tumors of the tendon sheath are semi-encapsulated, multilobulated lesions. They can displace other healthy structures, which can make surgical resection difficult, especially to preserve healthy tissue.

3.- The use of magnification loupes is essential to reduce the risk of recurrence, as shown in multiple studies, where the main risk factor of recurrence is the presence of residual tumor. Magnification loupes allow for correct identification of tumor tissue and proper dissection and separation of healthy tissue.

Conflicts of interests

The authors have no conflicts of interests.

Acknowledgements

Thanks to the pathological anatomy service of the Juarez Hospital in Mexico. Dr. José Rafael Peñavera Hernández, Dr. Luis Fernando Ramos Martínez PGY 3 Dr. Alejandro Osvaldo Hernández PGY1

References

1. Bogumill, G. P., Sullivan, D. J., & Baker, G. I. (1975). Tumors of the Hand. *Clinical Orthopaedics and Related Research*, 108, 214–222. <https://doi.org/10.1097/00003086-197505000-00035>

2. Bretón GMÁ, Hernández CD, et al. Lipoma gigante de primer espacio de mano. Diagnóstico diferencial con liposarcoma. *Rev Hosp Jua Mex*. 2008;75(3):230-234.
3. Mavrogenis, A. F., Panagopoulos, G. N., Angelini, A., Lesenský, J., Vottis, C., Megaloikonomos, P. D., ... Papagelopoulos, P. J. (2017). Tumors of the hand. *European Journal of Orthopaedic Surgery & Traumatology: Orthopedie Traumatologie*, 27(6), 747–762. <https://doi.org/10.1007/s00590-017-1984-y>
4. Lanzinger, W. D., & Bindra, R. (2013). Giant Cell Tumor of the Tendon Sheath. *The Journal of Hand Surgery*, 38(1), 154–157. <https://doi.org/10.1016/j.jhsa.2012.11.001>
5. Tambe, S., Bhobe, M., & Jerajani, H. (2015). Giant cell tumor of the tendon sheath mimicking a plexiform neurofibroma. *Indian Dermatology Online Journal*, 6(3), 201. <https://doi.org/10.4103/2229-5178.156407>
6. Adams EL, Yoder EM, Kasdan ML. Giant cell tumor of the tendon sheath: experience with 65 cases. *Eplasty*. 2012;12:e50. Epub 2012 Nov 12. PMID: 23185646; PMCID: PMC3499005.
7. Glowacki KA, Weiss AP (1995) Giant cell tumors of tendon sheath. *Hand Clin* 11(2):245–253.
8. Khurana, A., Singh, J. P., Preeti, Littlefield, Z., Young, S., & Shah, A. (2023). Demystifying Giant Cell Tumours of Tendon Sheath (GCTTS): A Case Series of 18 Cases with Review of Literature. *Indian Journal of Orthopaedics*, 57(11), 1858–1873. <https://doi.org/10.1007/s43465-023-00990-8>
9. Ge, Y., Guo, G., You, Y., Li, Y., Xuan, Y., Jin, Z.-W., & Yan, G. (2019). Magnetic resonance imaging features of fibromas and giant cell tumors of the tendon sheath: differential diagnosis. *European Radiology*, 29(7), 3441–3449. <https://doi.org/10.1007/s00330-019-06226-4>
10. Darwish FM, Haddad WH. Giant cell tumour of tendon sheath: experience with 52 cases. *Singapore Med J*. 2008;49(11):879-82.
11. Williams, J., Hodari, A., Janevski, P., & Siddiqui, A. (2010). Recurrence of giant cell tumors in the hand: A prospective study. *The Journal of Hand Surgery.*, 35(3), 451–456.
12. Ozben, H., & Coskun, T. (2019). Giant cell tumor of tendon sheath in the hand: analysis of risk factors for recurrence in 50 cases. *BMC Musculoskeletal Disorders*, 20(1). <https://doi.org/10.1186/s12891-019-2866-8>
13. Codesal, A., Maldonado, J. A., & Benavente, P. (2016). Tumor de células gigantes de la vaina tendinosa de la mano. Estudio de la epidemiología, eficacia de las pruebas de imagen en su diagnóstico y análisis de la recidiva. *Revista Iberoamericana de Cirugía de La Mano*, 44(01), 008-012. <https://doi.org/10.1016/j.ricma.2016.01.003>
14. Kolisetty, P. V., Ali, S. S., Ahmad, I., Sudhy, I. K., Prakash, O., & Kishore, Y. R. (2024). Giant Cell Tumor of the Tendon Sheath of the Hand: Analysis of Factors Impacting Recurrence. *Indian Journal of Plastic Surgery*, 57(02), 123–128. <https://doi.org/10.1055/s-0044-1779657>

Miguel Angel Breton
Plastic Surgery Department
Hospital Juarez de Mexico
Mexico City, Mexico